Website: jsci.utq.edu.iq

Volume 7, Number 1, June 2019

Email: jsci@utq.edu.iq

Effect of sertraline and fluoxetine on the reproductive abilities of male rats *Rattus norvegicus*

¹Zaman Subhi Madlool^{*}

¹Satar Abood Faris

²Ali M. Hussein

College of Education for Pure Science - University of Thi-Qar, Iraq
 College of Agriculture – University of Sumer, Iraq

*Email:- Zaman4128@gmail.com

Abstract:-

The present study was designed to know the effect of sertraline and fluoxetine on the reproductive abilities of male rats. The experiment consisted of five groups (each group contains of 5 males), the first (control) group was injected (I.P) with 0.25ml of normal saline, the second group was injected with sertraline (10 mg / kg), the third group was injected with sertraline (20 mg / kg), the fourth group was injected with fluoxetine (5 mg / kg) and the fifth group was injected with fluoxetine (10 mg / kg). The results showed a significant decrease (P ≤ 0.05) in the number of sperms and in the level of testosterone hormone and a significant increase (P ≤ 0.05) in the percentage of sperm deformities in all treated groups when compared with control group. The histologically examination showed that there was changes in the testis including the dissociation of the connective tissue in second and fifth groups, decrease in the number of spermatgonia, and Leydig cells, bloody congestion in third and fifth groups, hemorrhage and necrosis in forth group. **Key words:-** Fluoxetine, Sperms, Testis, Rats.

Introduction:-

The depression has increasing significantly among communities (Sadock and Sadock, 2000). Selective Serotonin reuptake inhibitors (SSRI) are one of antidepressants that are used to treat this disorder in the long and short term, as it is the first line drugs to treat this disorder (Bystritsky et al., 2013) . Selective Serotonin reuptake inhibitors (SSRI) increase serotonin concentration in synaptic cleft by inhibiting its reabsorption (Porter and Brums, 2000). fluoxetine and sertraline are selective Serotonin reuptake inhibitors that are used to treat depression and anxiety (Davies et al., 2016; Sanchez et al., 2014; Lu S et al., 2009). Treatment with SSRIs causes many hormonal and neurochemical changes associated with the central and peripheral nervous system, which are responsible for harmful effects on the reproductive system (Attia and Bakheet, 2013). SSRIs are known to cause harmful sexual effects such as erectile dysfunction and decreased libido (Csoka and Shipko, 2006).

Infertility is defined as inability to reproduce after 12 months of normal sexual life without using any contraindications for both sexes (Jungwirth *et al*., 2013). Drugs play a potential role in the causes of male

infertility. Recently, it has been found that SSRIs drugs may affect the signs of infertility (number of sperms, motility and morphology) (Brambilla *et al.*, 2005) .The present study aimed to investigate the effect of sertraline and fluoxetine on the reproductive abilities of male rats.

Material and method:-

Experimental Animals:-

Twenty five healthy male rats(*Rattus norvegicus*) 10-12 week old and weighting 190-210g were obtained from Department of Biology, Collage of Science, Thi-Qar university. The rats were housed in controlled temperature room (23-25) under a 12h- dark /12 h – light cycle .The animals given pellet diet and tap water *ad libitum*. The rats were divided into five groups (each group contain five males):

1- The first (control) group: injected with normal saline for 4 weeks.

2- The second group: injected with 10 mg /g of sertraline for 4 weeks.

3-The third group: injected with 20mg /g of sertraline for 4 weeks.

Website: jsci.utq.edu.iq

Volume 7, Number 1, June 2019

4- The fourth group : injected with 5mg /g of fluoxetine for 4 weeks.

5-The fifth group : injected with 10mg /g of fluoxetine for 4 weeks.

The rats were injected by intraperitoneal membrane.

Calculation of numbers of sperms in male rats:-

To investigate the effect of sertraline and fluoxetine on numbers of sperms, Scoto's method (1983) was used.

<u>Calculation of deformities of sperms in male</u> <u>rats:-</u>

To investigate effect of sertraline and fluoxetine on deformities of sperm, Wyrobek and Bruce's method (1975) was used.

Estimation of testosterone hormone concentration:-

To investigate effect of sertraline and fluoxetine on testosterone hormone, Kicklighter and Norman's method (1989) was used.

Histological section:-

To prepare tissue sections (testis), Bancroft and Gamble's method (2008) was used.

Statistical analysis:

Statically analysis were performed by using SPSS. The results were expressed as mean \pm standard error, p \leq 0.05 was considered as significant in this study.

Results:-

Effect of sertraline and fluoxetine on numbers and deformities of sperms in male rat:-

The results showed a significant decrease $(p \le 0.05)$ in the numbers of sperms in all treated groups compared with the control group. Also, the results showed a significant decrease in the third group comparison with the second, and the fifth group comparison with the fourth group as shown in table (1).

The comparison between the effects of sertraline and fluoxetine, the results showed a significant decrease ($p \le 0.05$) in the fourth group compared with the second and the fifth group compared with the third group.

The results showed a significant increase in the percentage of malformation of sperms in all treated groups compared with the control group. Also, the results showed non-significant increase in the percentage of malformation of sperms in the third group when compared with the second group and a significant increase in the fifth group compared with the fourth group as shown in table (1) and pictures (1-4).

Email: jsci@utq.edu.iq

The comparison between the effects of sertraline and fluoxetine, the results showed a significant increase in the second group compared with the fourth group and in the third group compared to the fifth group.

Table(1): Effect of sertraline and fluoxetine on numbers			
and deformities of sperms of male rats	(mean ±standard		
error)			

	Numbers of sperms	Percentage of
Groups	(×104)	deformities of
		sperms (%)
First group	535.80 ± 8.75	9.20 ± 3.19
(control)	а	а
Second group	419.80 ± 8.34	84.40 ± 2.30
	b	b
Third group	381.40 ± 5.41	88.00 ± 3.67
	с	b
Fourth group	377.00 ± 5.00	74.60 ±2.96
	d	d
Fifth group	361.20 ± 4.91	83.80 ±3.56
	е	e
L.S.D	7.82	3.83

Different letters refer to a significant differences at (P≤0.05)

Effect of sertraline and fluoxetine on concentration of testosterone hormone in male rats:-

The results showed a significant decrease $(p \le 0.05)$ in the concentration of testosterone in all treated groups compared with the control group. There was a significant decrease in the third group when compared with the second group and in the fifth group when compared with the fourth group as shown in table (2).

The comparison between the effects of sertraline and fluoxetine, the results showed a significant decrease in the second group compared with the fourth group and in the third group compared with the fifth group.

Website: jsci.utq.edu.iq

Volume 7, Number 1, June 2019

Email: jsci@utq.edu.iq

Table (2): Effect of sertraline and fluoxetine on concentration of testosterone hormone of male rats (mean ±standard error)

Groups	Concentration of testosterone (ng/mL)
Groups	testosterone (ng/mL)
First group (control)	2.02 ± 0.12
	а
Second group	1.18 ± 0.11
	b
Third group	0.51 ± 0.05
	с
Fourth group	1.35 ± 0.09
	d
Fifth group	1.01 ± 0.13
	е
L.S.D	0.13

Different letters refer to a significant differences at (P≤0.05)

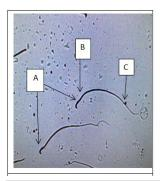

Picture (1) normal sperms from control group shows A-head ,B –mid piece , Ctail(100XH&E)



Picture (3) abnormal sperm(hook less) from treated group(100XH&E)

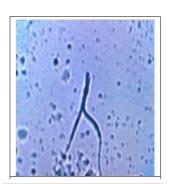

Picture (2) abnormal sperm(split tail) from treated group

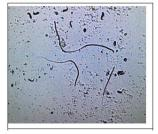

Picture (4) abnormal sperms(headless sperms) from treated group(100XH&E)

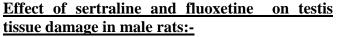

The results of the histological study of the animals of the control group showed its basic structure, which is composed of many seminiferous tubules, which contain all the stages of the spermatogenesis, seminiferous tubules dissociates from each other by the connective tissue as shown in picture (1).

The results of the histological study of animals with sertraline and fluoxetine showed treated histological changes including the dissociation of the (connective interstitial tissue tissue) between seminiferous tubules as shown in pictures(6,8 and 9), the decrease in the number of (spematogonia, sperm, levdige cells) as shown in pictures (6,7,8,and 8), congestion of the blood vessels as shown in pictures (7and 9) necrosis and bloody hemorrhage as shown in pictures (8).

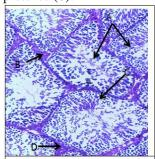

Picture(5) Cross section of testis from control group shows Aseminiferous tubules ,Bconnective tissue ,Cspermatogonia ,D-leydig

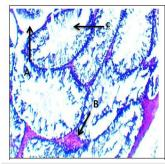

Picture (6) Cross section of testis from second group shows Adissociation of connective tissue, B-bloody hemorrhage ,C- decrease of number of spermatogonium , (400XH&E)

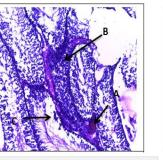

Picture (7) Cross section of testis from third group shows A- bloody congestion ,B –infiltration of inflammatory cells ,Cdecrease of sperms (400XH&E)

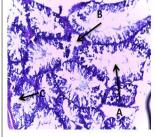

Picture 8) Cross section of testis from fourth group shows A- decrease of spermatogonia,B- ,Bdissociation of connective tissue, C-Necrosis (400XH&E)

Website: jsci.utq.edu.iq

Volume 7, Number 1, June 2019

Picture(9) Cross section of testis from fifth group shows A- bloody congestion ,B- dissociation of connective tissue ,C-decrease of spermatocytes D- decrease of leydig cells (400XH&E)

Discussion:-

The results of the current study showed a significant decrease in the number of sperms and increase in percentage of its deformities in the groups treated with sertraline and fluoxetine comparison with the control group.

The process of spermatogenesis in the testis depends on the axis of hormones hypothalamus pituitary - testicular (Babu et al., 2004 ; Ramaswamy and Weinbaur, 2014), the release of GnRH hormones from hypothalamus that stimulate the release of FSH and LH, FSH mediates in the process of spermatogenesis by the association with special receptors, LH stimulates the release of the testosterone by affecting on the cells of the Leydig by binding to its receptors found in the cells of Ledig (Babu et al., 2004; Ramaswamy and Weinbaur, 2014; Ahmed et al., 2014), Therefore, the decrease in the number of sperms is either due to a low concentration of testosterone and confirmed by this study ,or as a result of the effect on the hormones of FSH and LH, Erdemir et al. (2014) has shown a reduction in the concentration of FSH and LH hormones when taking antidepressants (escitalopram sertraline, fluoxetine, paroxetine).

Oxidative stress is associated with an increase in the rate of cellular damage caused by oxygen and oxygen derived -oxidants known as ROS (Tinkel *et al.*, 2012), which is an important factor in infertility causes (Aitken and Roman, 2008; Aktan *et al.*, 2013), The main targets of ROS are plasma membranes fats in a process called lipid peroxidation, it is recognized that testicular tissue and sperms are very sensitive to ROS attack due to the high content of unsaturated fatty acids in the sperms membranes (Aitken and Roman ,2008; Aktan *et al* ., 2013; Erdemir *et al* ., 2014; Sharma *et al* ., 2014) and here it is possible to correlate the decrease number of sperms and increase its deformities caused by ROS induced by antidepressants, Erdemir *et al* .(2014) has shown that sertraline and fluoxetine caused a high concentration of MDA, which a sign of oxidative stress, many studies have indicated that ROS caused a decrease in the number of sperms and increased its deformities (Agarwal *et al.*, 2006; Tremellen, 2008).

Email: jsci@utq.edu.iq

The decrease in the number of sperms may be due to the effect of oxidative stress on the Sertoli cells, which play an important role in the process of spermatogenesis Lector, (1996) suggests that oxidative stress directly affects Sertoli cells, which play an important role in spermatogenesis. The decrease in the number of sperms and increase its deformities can be attributed to the effect of free radicals on leydig cells and inhibition of testosterone secretion, which plays an important role in the spermatogenesis (Nishimura *et al.*, 2001).

Kumar *et al.* (2006) suggests that the spermicidal action by antidepressants is due to influencing ATP production by inhibition of oxidative phosphorylation in mitochondria of sperm, or by interacting with phosphate lipids in the mitochondrial membrane and interfering with the sulfhydrl group present in the sperm membrane. Sanocka and Kurpisz, (2004) suggest that free radicals cause decrease number of sperms and increased its deformities because they inhibit DNA synthesis and alteration of the structure of the sperms. Trividi *et al.* (2010) suggested that DNA damage leads to abnormalities in the head of the sperm.

The process of spermatogenesis depends on the safety of the testis tissue, which is the main site for the safe production, the results of the current study have shown clear tissue changes that may have a significant impact on the production of sperm. Moreover, the absence of serotonin receptors in the epididymis, testis, Leydig cells, Sertoli cells, and sperms encourages the hypothesis that SSRIs are likely to worsen semen standards and affect fertility (Erdemir *et al.*, 2014). The results of the present study showed a significant decrease in the level of testosterone in male rats treated with sertraline and fluoxetine.

This decrease in testosterone may be due to a defect in the process of its production from leydig cells that operate under the stimulation of LH hormone secreted from the pituitary gland, so any factor

Website: jsci.utq.edu.iq

Volume 7, Number 1, June 2019

Email: jsci@utq.edu.iq

affecting the secretion of this hormone or affect the its receptors have a negative impact on the production of testosterone and therefore low its concentration in the blood ,Dobashi *et al.* (2001) has shown that selective serotonin reuptake inhibitors increase the production of cortisol, which negatively affects LH receptors in leydig cells, thus causing dysfunction in the production of testosterone and low its concentration, Cortisol also inhibits certain enzymes involved in the production of steroid (Hartters *et al.*, 2000).

Or it may be because serotonin reuptake inhibitors increase the concentration of serotonin and increase serotonin will inhibit the activity of the enzymes involved in the production of steroid in testicular tissue and this process will lead to the reduction of testosterone (Hajak et al., 1996). The results of the reading of the histological section of the treated rats testis showed clear effects, including bloody congestion, necrosis and hemorrhagic, this may be due to changes in the mitochondrial membranes of the sperm cells, which result in a change in ATP production and thus reduce the amount of blood reaching to the cells and this leads to necrosis and death, Galal et al. (2015) has shown increased of programmed cell death in the testicular tissue after taking antidepressant fluvoxamine.

The histological sections of the testis showed the dissociation of the connective tissue between the seminiferous tubules, may be due to an increase in the LH hormone, which causes germ cells degradation (Sarkrar *et al.*, 2000; Fattahi *et al.*, 2009).

Presumably, exposure to drugs generates ROS in the body of the mammalia, which neutralizes the endogenous antioxidants (Abdel-Diam *et al.*, 2014), The imbalance between the production of ROS and antioxidants defence stimulates oxidative stress, which leads to fat, protein and DNA damage, consequently leading to Programmed cell death and necrosis (Mohmed *et al.*, 2015).

Csaba *et al.* (1998) showed that serotonin injections in adult rats cause atrophy of the testis, impotent in the process of spermatogenesis and inhibition in the production of steroids.

References:-

Abdel –Diam, M . (2014). Pharmacodynamics interaction of spirulina platensis with erythromycin in Egyptian Baladi bucks. *Small Rumin Res*, 120: 234-241.

- Agarwal, A., Gupta, S. & Sikka, S. (2006). The role of free radicals and antioxida-nts in reproduction. *Current Opinion in Obstetrics and Gynecology*, 18(3), 325-332.
- Ahmed, M., Ali, D., Harrath, A. H., Hussain, T., Al-Daghri, N., Alokail, M. S & Ghodesawar, M. A. G. (2014). Ultrastructural and hormonal changes in rat cauda epididymal spermatozoa induced by Boswellia papyrifera and Boswellia carterii. *Comptes rendus biologies*, 337(4), 250-257.
- Aitken, R. J. & Roman, S. D. (2008). Antioxidant systems and oxidative stress in the testes. *Oxid Med Cell Longev*, 1: 15–24.
- Aktan, G., Doğru-Abbasoğlu, S., Küçükgergin, C., Kadıoğlu, A., Özdemirlere ata, G. & Koçak-Toker, N. (2013). Mystery of idiopathic male infertility : is oxidative stress an actual risk?. *Fertility and sterility*, 99(5), 1211-1215.
- Attia,S . & Bakheeet, S .(2013). Citalopram at the recommended human dose after long term treatment is genotoxic for male germ cell .*Food Chem Toxicol*, *53pp5-181*.
- Babu, S. R., Sadhnani, M. D., Swarna, M., Padmavathi, P., & Reddy, P. P. (2004).
 Evaluation of FSH, LH and testosterone levels in different subgroups of infertile males. *Indian Journal of Clinical Biochemistry*, 19(1), 45-49.
- Bancroft, J.D. & Gamble, M.(2008). Theory and practices of histological technigue .2nd ed. *Churchill Elsevier . London, P: 56.*
- Brambilla, P., Cipriani, A., Hotopf, M. & Barbui, C. (2005). Side-effect profile of fluoxetine in comparison with other SSRIs, tricyclic and newer antidepressants: a meta-analysis of clinical trial data. *Pharmacopsychiatry*, *38*(02), 69-77.
- Bystritsky, A., Khalsa, S. S., Cameron, ME. & Shiffman, j. (2013) Current diagnosis and treatment of anxiety disorders. *Pharm Ther. pp30-57.*
- Csaba, Z., Csernus, V. & Gerendai, I. (1998). Intratesticular serotonin affects steroidogenesis in the rat testis. *Journal of neuroendocrinology*, *10*(5), 371-376.
- Csoka, A. & Shipko, S. (2006). Persistent sexual side effects after SSRIs discontinuation. *Psychother Pschosom*,75pp8-187.
- Davies, S., Mulsant, B., Flint, A., Meyers, B. & Rothschild, A.(2016). SSRIs antips-yochotic

Website: jsci.utq.edu.iq

Volume 7, Number 1, June 2019

Email: jsci@utq.edu.iq

combination in psychotic depression; sertraline pharmacokinetic in the presence of olanzapine, a brief report from the stopped study. Hum psychopharm-acol ;31pp 5-281.

- Dobashi, M., Fujisawa, M., Yamazaki, T., Okuda, Y., Kanzaki, M., Tatsumi, N. & Kamidono, S. (2001). Inhibition of steroidogenesis in Leydig cells by exogenous nitric oxide occurs independently of steroidogenic acute regulatory protein (star) mRNA. *Archives of andrology*, 47(3), 203-209.
- Erdemir, F., Atilgan, D., Firat, F., Markoc, F., Parlaktas, B. S. & Sogut, E. (2014). The effect of sertraline, paroxetine, fluoxetine and escitalopram on testicular tissue and oxidative stress parameters in rats. *International braz, J, urol, 40(1,100-108).*
- Fattahi, E., Parivar, K., Jorsaraei, S. G. A. & Moghadamnia, A. A.(2009). The effects of diazinon on testosterone, FSH and LH levels and testicular tissue in mice. *Iranian Journal of Reproductive Medicine*, 7(2).
- Galal, A. A., Alam, R. T. M. & Abd El-Aziz, R. M. (2016). Adverse affects of long –term administration of fluvoxamine on haematology, blood biochemistry and ferttility in male albino rats: a possible effect of cessation Andrologia, 48(9),1002-1010.
- Hajak, G., Rodenbeck, A., Adler, L., Huether, G., Bandelow, B., Herrendorf, G. & Rüther, E. (1996). Nocturnal melatonin secretion and sleep after doxepin administration in chronic primary insomnia. *Pharmacopsychiatry*, 29(05),187-192.
- Härtter, S., Grözinger, M., Weigmann, H., Röschke, J., & Hiemke, C. (2000). Increased bioavailability of oral melatonin after fluvoxamine coadministration. *Clinical Pharmacology & Therapeutics*, 67(1), 1-6.
- Jungwirth, A., Giwercman, A., Tournaye, H., Diemer, T., Kopa, Z., Dohle, G., & EAU Working Group on Male Infertility. (2013). European Association of Urology guidelines on Male Infertility: the 2012 update. *European urology*, 62(2),324-332.
- Kicklighter, E.J. and Norman, R.J. (1989). Clin. Chem. 43:654-660.
- Kumar, V. S., Sharma, V. L., Tiwari, P., Singh, D., Maikhuri, J.P., Gupta G & Singh MM. (2006). The spermicidal and antitrichomonas

activities of SSRI antidepressants. *Bioorg Med Chem Lett* **16**,2509–2512.

Lector, C. (1996). Oxidative stress and role of antioxidants in normal and abnormal sperm function. *Frontiers in Bioscience*, *1*, e78 86.

- Lu, S., Zhao, Y., Hu, H. & Zhang, H. (2009). Combined use of phosphodiesterase -5 inibitors and selective serotonin reuptake inhibitors for temporary ejaculation failure in couple undergoing assisted reproductive technologies. Fertil Steril; 91pp8-1806.
- Mohamed, A. A. R., Galal, A. A., & Elewa, Y. H. (2015). Comparative protective effects of royal jelly and cod liver oil against neurotoxic impact of tartrazine on male rats braimn pups. *Acta histochemica*, *117*(7), 649-658.
- Nishimura, K., Matsumiya, K., Tsujimura, A., Koga, M., Kitamura, M., & Okuyama, A. (2001). Association of selenoprotein P with testosterone production in cultured Leydig cells. *Archives of andrology*, *47*(1), 67-76.
- Porter, M .& Brums, J.(2000). Effect of prolactin on follicle-stimulating hormone receptor binding and progesterone production granulosa cells. University of Vermont collage of medicine ,Burlington USA 73:99-105.
- Ramaswamy, S., & Weinbauer, G. F. (2014). Endocrine control of spermatogenesis: Role of FSH and LH/testosterone. *Spermatogenesis*, 4 (2), e996025.
- Sadock, B. J. & Sadock, V. A(2000). Comprehensive text book of psychiatry. 7th ed.Baltimor lipincott Williams and Wilkins, pp:1441-1503.
- Sanchez, C., Reine, E. H. & Montgomery, S. A. (2014). AComparative review of ecital -opram, paroxetine and sertraline: are they all alike ? Int Clin Psychopharacol :pp
- Sanocka, D. & Kurpisz, M. (2004). Reactive oxygen species andsperm cells. Reprod Biol Endocrinal 2(12) pp: 1-7.
- Sarkar, R., Mohanakumar, K. P., & Chowdhury, M. (2000). Effects of an organophosphate pesticide, quinalphos, on the hypothalamopituitary-gonadal axis in adult male rats. *Journal of reproduction and fertility*, *118*(1),29-38.

Website: jsci.utq.edu.iq

Volume 7, Number 1, June 2019

Email: jsci@utq.edu.iq

- Scoto, B. (1983). Effect of agents genotoxic in morphology spermatozoid in testis.Ph.D, Thesis in biology, University of Valparaiso, Chil.
- Sharma, P., Singh, R. & Jan, M. (2014). Dosedependent effect of deltamethrin in testis, liver, and Kidney of wistar rats. *Toxicology international*, 21(2), 131.
- Tinkel, J., Hassanain, H. & Khouri, S. J. (2012). Cardiovascular antioxidant therapy areview of supplements, pharmacotherapies, and mechanisms. Cardiologyin *review*, 20(2),77-83.
- Tremellen, K. (2008). Oxidative stress and male infertility – aclinical perspective. *Human reproduction update*, *14*(3), 243-258.
- Trivedi, P. P., Kushwaha, S., Tripathi, D. N., & Jena, G. B. (2010). Evaluation of male germ cell toxicity in rats: correlation between sperm head morphology and sperm comet assay. *Mutation Research/Genetic Toxicology*, 703(2), 115-121.
- Wyrobek, A. & Bruce, W.(1975). Chemical induction of sperm abnormalities in mice. Proc. Natl. Acad. Sci., 72(11) Pp: 4425-4429.